

Dermatofibroma Medical Discussion: Background, Physical Exam Dermatofibromas have a rubber-like feel to them and are felt under the skin. Like many skin abrasions, they itch or create slight pain if they are touched or bumped. Because they are generally discovered on the legs, they frequently hemorrhage when they are shaved over. Call the specialist group at Asheboro Dermatology & Skin Clinic with questions or problems you have regarding dermatofibroma or other skin developments. Consequently, you may opt to have the sore completely excised. Nevertheless, medical professionals warn that the permanent mark the surgical procedure leaves behind might look more visually unattractive than the dermatofibroma. To conclude, [Fat Freezing Treatment](#) dermatofibroma is an usual skin sore that you could establish as an adult. Dermatofibroma is typically very easy to identify clinically, supported by dermoscopy. One of the most typical dermoscopic pattern is a main white area surrounded by a faint pigment network. Nonetheless different patterns may be seen in skin of colour. If you assume you have a Dermatofibroma, or have any kind of issues concerning your skin, do not hesitate to connect to us at Beauty Dermatology. Atypical patterns include erythema, bluish-green staining at the center, and chrysalis looks. Dermatofibromas are typically singular but may occur in bigger numbers. Irregular and uncommon discussions may also happen in dermatofibroma. When greater than 15 are present, which is unusual, several dermatofibromas are stated to be existing.

Why It Really Feels "stuck"

Additionally, they are seen a lot more commonly in women than in males. While they are typically only seen on legs, dermatofibromas can be located at any type of place on the body. They are commonly discovered in females and are typically extremely tiny in size as they are commonly much less than a centimeter. While dermatofibromas are usually asymptomatic, some individuals might experience itching or light discomfort, especially if the growth is aggravated by clothes or trauma.

Skin Problem

- Purpose and positioning of services
- Ubie Doctor's Note is a solution for educational objectives.
- Lateral compression of the lesion led to dimpling of the skin.
- Yet those that change in size, form, or color could indicate skin cancer.
- Nevertheless, physicians warn that the irreversible mark the surgery leaves behind might look more visually unsightly than the dermatofibroma.
- A keloid is a bump of scar cells that expands past a wound's bounds.

Recovery depends upon the therapy kind, the body website, and your skin's propensity to mark. A shave strategy removes raised surface parts, however might not get rid of the complete depth of the dermatofibroma. This indicates it can be much less reputable for complete removal. We have just terrific points to say about Dr. Hudson and his group. They are experienced, kind and they make the effort to pay attention. It is difficult to accurately identify how amazing Dr. Hudson is. Although regular DFs are easily identified both clinically and histologically, the presence of versions can make complex medical diagnosis and may call for biopsy verification. A dermatofibroma, additionally called a benign fibrous histiocyoma, is a common, benign, and scar-like blemish. They commonly show up on the legs and have a greater incidence in women. This sore typically causes no symptoms besides the changes in skin look, though they can become scratchy or even uncomfortable. The histopathologic attributes consist of hyperplasia of the epidermis and basic cell hyperpigmentation layer, which is called the 'unclean finger nail' sign. Nevertheless, a number of histological variants do take place, including mobile, aneurysmal, atrophic, and atypical dermatofibroma. Therefore it dimples easily when the skin is lightly squeezed from the sides of the sore.

What autoimmune disease creates dermatofibroma?

Several dermatofibromas can be related to a number of systemic conditions including physiologic adjustments of pregnancy [12], chromosomal abnormalities such as Down disorder [11], metabolic disruptions such as hypertriglyceridemia [18], hematologic disorders [4, 36], immunodeficiencies such as HIV [5], and ...



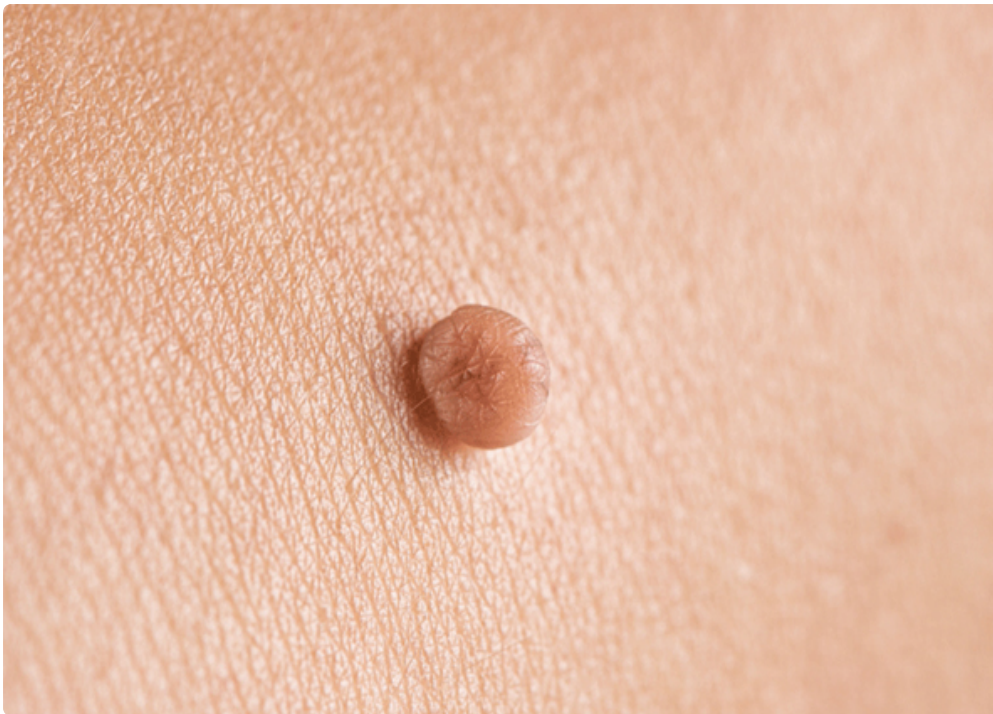

If You Have Any Kind Of Benign Lesions, A Recommendation From A Doctor Is Not Required For Evaluation Contact Us Today

A lot more common in dark skin, keloids can form anywhere, yet typically they're on earlobes, shoulders, the top back, chest, or cheeks. They're not harmful, so if they do not irritate you, you can leave them alone. However if one is too big or scratchy, you can have it dealt with or gotten rid of. To avoid them, avoid piercings or surgery you do not need. If a nodule comes to be irritated or you don't such as the method it looks, a doctor can slash off the top of the nodule with a medical scalpel. Both genetic [51] and obtained [52] instances of multiple gathered dermatofibromas have actually been reported. Dermatofibromas are mainly a cosmetic hassle, although they can rarely be tender. They can likewise be in the method of cutting one's legs and can obtain nicked or cut.

