

What Is Dermatofibroma? Nevertheless, online tools are just a beginning point-- they do not replace medical care. In the huge majority of cases, a dermatofibroma is harmless. Cryotherapy, cut biopsy and laser treatments are hardly ever entirely effective. Analysis excision or skin biopsy is embarked on if there is an [Cryosonic's rapid procedure for skin blemishes](#) atypical attribute such as recent enlargement, ulceration, or unbalanced frameworks and colours on dermoscopy.

Will Elimination Leave A Mark?

Both genetic [51] and gotten [52] instances of multiple clustered dermatofibromas have been reported. Dermatofibromas are mostly an aesthetic annoyance, although they can seldom be tender. They can also be in the way of cutting one's legs and can get nicked or cut.

What type of doctor eliminates dermatofibromas?

Reoccurrence is unusual when treated by an experienced dermatologist. Total excision or appropriate laser ablation generally eliminates the sore entirely.

Dermatofibroma Removal Lotion: What's Realistic And What's Marketing

- If you desire the most reliable "this is gone" choice, excision is typically the gold requirement.
- Lots of people will certainly as a matter of fact have numerous dermatofibromas.
- Situations of abnormally fast growth exist, but the majority of dermatofibromas stay fixed for years or continue indefinitely.
- Three independent reviewers picked appropriate short articles, guaranteeing a comprehensive evaluation of the existing literary works.
- From the first day Dr. Hudson has actually constantly made sure to invest quality time with us, never ever rushing, responding to any kind of and all of our concerns, making us feel very comfy and well informed at each go to.
- When a healthy protein called keratin connects up your hair follicles, you can obtain small sharp pimples, a problem called keratosis pilaris.

Therapy is unneeded however these growths can be cosmetically concerning. Surgical excision is very reliable at removing dermatofibroma though it carries a high probability of scarring. Other treatment approaches have actually been used successfully but complete resolution of the lesion is uncommon and reoccurrence prevails. Almost all grownups have moles-- level or a little raised round areas. DF is a common benign skin sore that is generally asymptomatic however can provide with medical and histological manifestations. Although the exact root cause of DF continues to be questioned, evidence suggests that aspects like regional trauma and inflammatory responses contribute in its start. The presence of a number of versions complicates medical diagnosis and highlights the significance of histological confirmation to distinguish DF from deadly mimickers. Unlike a mole, however, when a dermatofibroma is pinched, it dimples because it is attached to the skin underneath. When a mole is squeezed, it ends up being higher from the skin surface. DF and its variations exhibit a wide range of histopathological and medical appearances.

The Difference Between Moles and Skin Tags



Mole



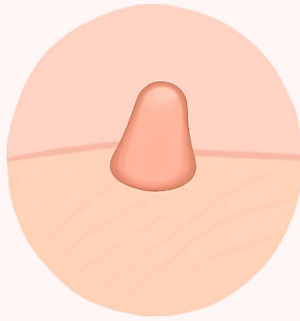

Skin Tag

Before Milia Extraction

